

ISHLT CONSENSUS STATEMENTS

A 2010 working formulation for the standardization of definitions of infections in cardiothoracic transplant recipients

Shahid Husain, MD, MS,^a Martha L. Mooney, MD, MS, FACP,^b Lara Danziger-Isakov, MD, MPH,^c Frauke Mattner, MD, PhD,^d Nina Singh, MD,^e Robin Avery, MD, FIDSA,^c Michael Ison, MD, MS,^f Atul Humar, MD, MSc,^g Robert F. Padera, MD, PhD,^h Leo P. Lawler, MD, FRCR,ⁱ Andy Fisher, PhD, FRCP,^j Richard J. Drew, MD,ⁱ Kate F. Gould, MBBS, MRCP, FRCP,^k Amparo Sole, MD, PhD,^l Sean Studer, MD, MSc,^m Patricia Munoz, MD,ⁿ Lianne G. Singer, MD, FRCPC,^a and Margaret Hannan, MD, FRCP, FRCPath,ⁱ for the ISHLT Infectious Diseases Council Working Group on Definitions

From the ^aDivision of Infectious Diseases, Transplant Infectious Diseases, University Health Network, University of Toronto, Toronto, Ontario, Canada; ^bEastern Virginia Medical School, Sentara Norfolk Transplant Center, Norfolk, Virginia; ^cCenter for Pediatric Infectious Diseases, Department of Infectious Disease, Medicine Institute, The Cleveland Clinic, Cleveland Clinic Lerner College of Medicine of Case Western Reserve University, Cleveland, Ohio; ^dInfection Control and Hospital Epidemiology, Institute for Medical Microbiology, Hannover Medical School, Hannover, Germany; ^eDivision of Infectious Diseases, Veteran Affairs Hospital, University of Pittsburgh, Pittsburgh, Pennsylvania; ^fDivisions of Infectious Diseases and Organ Transplantation, Northwestern University, Feinberg School of Medicine, Chicago, Illinois; ^gDepartment of Medicine, Division of Infectious Diseases, University of Alberta, Edmonton, Alberta, Canada; ^hDepartment of Pathology, Brigham and Women's Hospital, Harvard Medical School, Boston, Massachusetts; ⁱRespiratory Transplant Medicine, Newcastle University, Institute of Transplantation, Freeman Hospital, Newcastle Upon Tyne, UK; ^jMater Misericordiae University Hospital, Dublin, Ireland; ^kHealth Protection Agency Newcastle upon Tyne Hospitals NHS Foundation Trust, Newcastle, UK; ^lHospital Universitario La Fe, Valencia, Spain; ^mDivision of Pulmonary & Critical Care, Newark Beth Israel Medical Center, Newark, New Jersey; and ⁿClinical Microbiology and Infectious Diseases, Hospital General Universitario Gregorio Marañón, Universidad Complutense, Madrid, Spain.

In the absence of standardized diagnosis and the presence of unique clinical syndromes, it is not surprising that considerable differences exist in the number of reported incidences of disease and the outcomes of various infections in cardiothoracic transplant (CTTX) recipients. Publications to date have employed variable and heterogeneous definitions of CTTX-related infections, thereby limiting the comparison between the types and incidence of infections and the generalizability of these data across transplant centers. Currently, there are no standard international definitions for infections uniquely related to CTTX, with the exception of Chagas disease and toxoplasmosis.¹ The purpose of the present working formulation is to provide consensus-derived expert opinion of definitions for infections in CTTX for epidemiologic, research and registry data use.

Scope

Standard definitions of infections specifically related to CTTX will allow for meaningful comparison of the type and incidence of these infections between different types

of CTTXs, different regimens of immunosuppression and between different transplant centers, thereby improving the reporting of infection-related morbidity and mortality after cardiothoracic transplantation. The definitions proposed herein are suitable for epidemiologic investigations and are intended to facilitate clinical decision-making.

The definitions described in what follows have been reviewed and approved by a multidisciplinary working group of The International Society for Heart and Lung Transplantation (ISHLT).

Source

These definitions were adapted from surveillance definitions of healthcare-associated sinusitis, tracheobronchitis and pneumonia, used in reporting to the National Healthcare Safety Network (NHSN) and the Centers for Disease Control and Prevention's (CDC) surveillance system for patient and healthcare personnel safety.² Definitions of invasive fungal infection (IFI) were based on those proposed by the European Organization for Research and Treatment of Cancer and the Mycoses Study Group of the National Institutes of Health (EORTC/MSG),³ whereas definitions from the American Society of Transplantation and other source documents represented the foundation for defining viral infections.^{1,4}

Reprint requests: Shahid Husain, MD, MS, Division of Infectious Diseases and Multi-organ Transplantation, University Health Network/University of Toronto, NCSB 11C-1206, 200 Elizabeth Street, Toronto, ON M5G 2C4, Canada. Telephone: 416-340-4800 (ext. 3144). Fax: 416-340-5442.

E-mail address: E-mail address: shahid.husain@uhn.on.ca

Table 1a Bacterial Pneumonia and Colonization in CTTX

Infection	Signs/symptoms	Radiology	Microbiology/pathology	Histopathologic evidence of AR
Proven pneumonia, acute rejection (AR)- associated <i>OR</i> not AR associated	At least one of the following: <ul style="list-style-type: none"> ● Fever >38°C or hypothermia <36.5°C with no other recognized cause ● Leukopenia (<4,000 WBC/mm³) or leukocytosis (≥15,000 WBC/mm³) And at least two of the following: <ul style="list-style-type: none"> ● New-onset of purulent sputum <i>OR</i> change in character/quantity of sputum <i>OR</i> increased respiratory secretions suctioned ● New-onset or worsening cough, dyspnea, tachypnea, <i>OR</i> pleural rub, rales <i>OR</i> bronchial breath sounds ● Worsening gas exchange (O₂ desaturations, PaO₂/FIO₂ ≤240, increased O₂ requirements, increased ventilation demands) ● Pleural effusion 	New/worsening radiographic changes on chest X-ray or CT scan	At least one of the following: <ul style="list-style-type: none"> ● Positive growth in blood culture unrelated to other source ● Positive growth in culture of pleural fluid ● Positive respiratory culture (sputum, bronchial secretions, BAL, bronchial protected sterile brushing) ● ≥5% BAL-obtained cells containing intracellular bacteria on direct microscopic exam 	AR may be present or absent or not investigated
Probable pneumonia	As for proven	As for proven	Negative microbiology <i>PLUS</i> absence of AR by histopathology	AR must be excluded
Possible pneumonia	As for proven	As for proven	Microbiology negative or not performed <i>PLUS</i> concomitant clinical diagnosis of AR (without histopathology)	No histopathology performed
No pneumonia, proven AR	As for proven	As for proven	Negative microbiology <i>PLUS</i> AR proven by histopathology	Histopathologic evidence of AR
Colonization	Asymptomatic <i>OR</i> no significant changes in symptoms; stable PFT; normal bronchoscopy without: <ul style="list-style-type: none"> ● Endobronchial erythema <i>AND</i> ● Purulent secretions 	Absent or unchanged	Recovery of pathogen in absence of clinical or radiographic changes	AR present or absent

Bacterial infection overview

All bacterial infections

Bacterial infections are a major contributor of complications in the early post-transplant period in heart- and lung-transplanted patients.^{5,6} Some bacterial infections (e.g., pre-transplant colonization or donor-derived infections) have unique issues and implications in CTTX recipients^{5,7-12}; therefore, the definitions for these infections for epidemiologic, research or ISHLT registry purposes are specifically addressed herein. Many other bacterial infections (e.g., methicillin-resistant *Staphylococcus aureus* or vancomycin-resistant enterococcus) are present similarly across hospitalized patients and solid-organ transplant (SOT) recipients and are therefore not directly addressed in what follows.

The existing literature in CTTX has largely classified bacterial infections as “early” (e.g., post-operative) or “late” onset after transplantation, allowing transplant clinicians to determine the source of these infections and focus prevention strategy and early empirical antibiotic treatment regimens on the temporal onset of these infections. A further timeline is used to classify all infections diagnosed in the hospital setting as nosocomial, with onset 48 hours after the patient is admitted to the hospital, and community-acquired infection, with onset at the time of admission or within 48 hours of admission. The latter definitions of infection may be artificial in the setting of CTTX as some infections, although related to healthcare and immunosuppression, may not occur within the established time-line of nosocomial infections. To fully appreciate the impact of the potential source of infection, we propose using the categories of nosocomial (after 48 hours

Table 1b Bacterial Tracheobronchitis and Bronchial Anastomotic Infections in Lung Transplant Recipients

Infection	Signs/symptoms	Radiology	Microbiology	Histopathologic evidence
Proven tracheobronchitis	At least one of the following: <ul style="list-style-type: none"> ● New-onset purulent sputum OR change in character/quantity of sputum OR increased respiratory secretions suctioned ● New-onset or worsening cough, dyspnea, tachypnea AND ● One or more endobronchial lesions (erythema, ulceration, necrosis and pseudomembrane formation, including at the site endobronchial stent) without an alternative diagnosis and without evidence of invasive parenchymal disease (Figure 1b) 	Negative chest X-ray OR one CT scan without the following: <ul style="list-style-type: none"> ● New/progressive and persistent infiltrate ● Consolidation ● Cavitation May be positive if concurrent pneumonia is present	At least one of the following: <ul style="list-style-type: none"> ● Positive respiratory culture (sputum, bronchial secretions or tissue, BAL, bronchial protected sterile brushing) 	Histology showing inflammation with organisms or positive culture from the sterile tissue ALONE
Probable tracheobronchitis	As for proven	As for proven	As for proven	Negative histology
Proven bronchial anastomotic infection	At least one of the following: <ul style="list-style-type: none"> ● New-onset purulent sputum OR change in character/quantity of sputum OR increased respiratory secretions suctioned ● New-onset or worsening cough, dyspnea, tachypnea AND endobronchial lesions (erythema, ulceration, necrosis and pseudomembrane formation) restricted to the site of anastomosis without involvement of other parts of bronchial tree or lung parenchyma 	As for proven tracheobronchitis; may be positive if concurrent pneumonia is present	As for proven tracheobronchitis	As for proven tracheobronchitis
Probable bronchial anastomotic infection	As for proven	As for proven	As for proven tracheobronchitis	Negative histopathology

of hospitalization) and community-acquired (prior to 48 hours of hospitalization) with the added category of community-acquired “transplant-related” infections. This category would include infections by pathogens acquired by the CTTX patient prior to time of transplantation and that are clearly related to the immunocompromised state of the CTTX patient after transplantation that may increase the risk for specific bacterial pathogens that are not common in the community. These pathogens may be related to the donor or the recipient via pre-transplant colonization of the respiratory or gastrointestinal (GI) tract and can be therefore regarded as “transplant-related” in this setting.^{12,13} It is also to be noted that community-acquired pneumonia may be transplant-related if caused by organisms that are typically

associated with transplants (e.g., fungal, multidrug-resistant or atypical bacteria).

Respiratory bacterial infections

Respiratory bacterial infections occur frequently in lung transplant recipients. In one study, 72 episodes per 100 lung transplants per year were reported.¹⁴ The source of bacteria-causing pneumonia in lung transplant recipients may be the donor, the recipient or the hospital environment. Nosocomial transmission from other patients or healthcare workers can occur when hand hygiene or appropriate respiratory isolation measures for other hospitalized infected patients are not routinely practiced.^{11,15–19}

The definitions of bacterial pneumonia present significant challenges in CTTX. Frequent use of empirical anti-bacterial agents prior to specimen collection and the possibility of concurrent allograft rejection make the use of standard guidelines, as presented by the Centers for Disease Control and Prevention (CDC) for healthcare-associated infections (HCAs), difficult to apply.² In addition, some microbiologic diagnostic procedures may not be routinely practiced at many transplant centers and this may limit the employment of diagnostic criteria for infections that require quantification of bacterial colony-forming units per milliliter in the bronchoalveolar lavage (BAL) samples. This methodology has not been validated in the immunocompromised host and is not standardized across institutions. Further, the thresholds proposed may underestimate the episodes of bacterial pneumonia in the CTTX population,²⁰ where early empirical intervention with anti-microbial agents prior to obtaining the samples with suspected pneumonia is common practice. Presence of endobronchial stents in lung transplant recipients further complicates the picture in defining various clinical syndromes.

For these reasons, a specific classification of bacterial pneumonias in CTTX recipients is proposed based on radiographic findings, clinical symptoms, microbiology and histopathology (including consideration of acute rejection in lung transplant patients).

In lung transplant recipients, the use of differential cytology in BAL may be helpful.^{21–23} The predominance of neutrophils with intracellular bacteria (hematoxylin–eosin and gram stain) is more suggestive of the presence of a bacterial pneumonia than a high proportion of lymphocytes or eosinophils in BAL. On the other hand, a lymphocytic or eosinophilic BAL could indicate an acute graft reaction, although cytomegalovirus (CMV), other viruses and atypical pathogens would need to be ruled out.

Acute rejection (AR) of the graft in lung transplant recipients presents a significant consideration in the diagnosis of all pneumonias, including those due to bacteria. There are frequent clinical scenarios where distinction between rejection and infection is critically dependent upon histopathologic findings. In many cases, evidence for infection and rejection co-exist. Therefore, in the setting of lung transplantation, the diagnosis of bacterial (or any) pneumonia is more precisely defined by the confirmation or exclusion of AR when microbiologic criteria are not met.²⁴

The determination of AR requires histologic examination. If an AR is documented and clinical and laboratory criteria for bacterial pneumonia are also fulfilled, the diagnosis of AR and concomitant pneumonia is possible.²⁴ Accordingly, pneumonia should be indicated as pneumonia combined with an AR.

Respiratory bacterial infection diagnostic tools

- Direct examination by light microscopy [gram stain, modified acid-fast bacilli (AFB) stain for *Nocardia* spp, AFB stains for *Mycobacteria*].
- Culture (including rapid culture methods for *Legionella* spp, *Mycobacteria* spp and prolonged culture periods for detection of bacteria-causing infective endocarditis).
- BAL cell analysis: rule-out contamination with <1% epithelial cells,²⁰ then quantitative, semi-quantitative or qualitative culture of BAL material or lung biopsy, if available.
- Quantitative, semi-quantitative or qualitative cytology of BAL.
- Histopathology: special staining of lung tissue (if available) for bacteria (i.e., Brown and Brenn stain), *Mycobacteria* (AFB stain/auramine) and atypical bacteria (Fite stain for *Nocardia*, etc.).
- Nucleic acid amplification [including polymerase chain reaction (PCR) methods and real-time PCR] methods for atypical respiratory bacteria (*Legionella*, *Chlamydia* and *Mycoplasma* spp).
- Enzyme immunoassays (EIA) antigen tests for pneumococcal and legionella antigens from urine samples).
- Serology (may be useful for research purposes only in select study designs).

Definitions of bacterial pneumonia and colonization in CTTX are given in Table 1a, whereas the definitions of tracheobronchitis are given in Table 1b.

General comments regarding bacterial pneumonia/tracheobronchitis

1. Ventilator-associated pneumonia should be designated when reporting data. A distinction should be made between non-invasive and invasive ventilation.
2. Aspiration pneumonia should be considered if the criteria are fulfilled for pneumonia (Table 1a). The cause of this type of pneumonia should be noted.
3. Multiple or concurrent episodes of post-transplant pneumonia may occur. To determine a new episode in a single patient, resolution of the initial infection must be determined by clinical, laboratory or histologic evidence. The isolation of a new pathogen alone is not indicative of a new episode of pneumonia. In contrast, a second pneumonia may develop in a patient after single lung transplantation. Here, the contralateral lung may develop an “independent” pneumonia by another organism.
4. Sputum samples are frequently contaminated with airway colonizers (e.g., coagulase-negative *Staphylococcus* and *Enterococcus* spp), and therefore must be interpreted cautiously.
5. The interferon-gamma release assay (IGRA) serum test is not recommended for diagnosis of acute tracheobronchitis disease, although a positive result is an indication of latent disease or recent infection and a useful screening test if baseline IGRA testing is performed prior to transplantation.²⁵
6. Episodes of airway colonization are not recorded as infections.

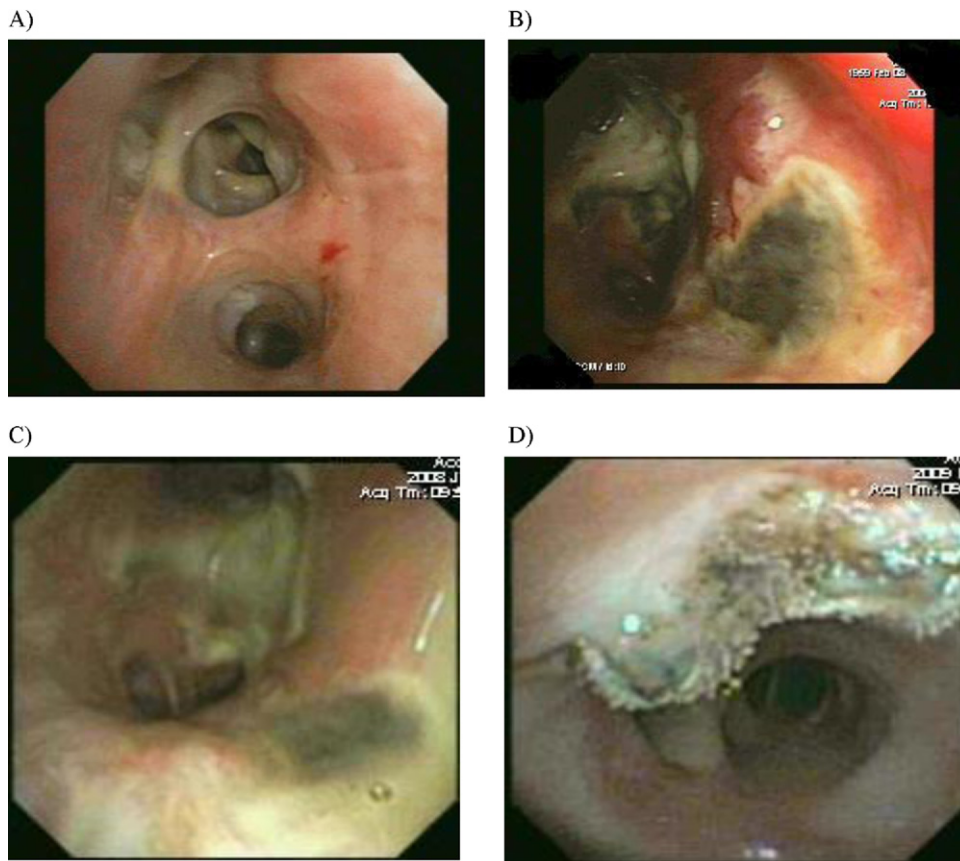

Figure 1 Presentations of tracheobronchitis (TrB) and bronchial anastomotic infection (BAI) in lung transplant recipients. (A) Normal bronchoscopy. (B) Bacterial tracheobronchitis. (C) Fungal tracheobronchitis. (D) Bronchial anastomotic infection.

7. Histologic representation of chronic graft rejection may not impact the diagnosis of bacterial pneumonia. Therefore, it is not included as criteria for pneumonia definition.²⁶
8. The definition of “possible pneumonia” category allows recording of pneumonia after lung transplantation even if required diagnostic procedures were missed, which may occur with prior anti-microbial treatment or delay in diagnostic testing, etc.
9. In lung transplant recipients, it is desirable to always give additional information if evidence of acute graft rejection exists either by clinical or by histopathologic diagnosis.
10. It is possible to have concurrent infections—pneumonia with sinusitis or anastomotic tracheobronchitis.
11. Quantification of organisms in BAL is not considered essential for the diagnosis of ventilator-associated pneumonia (VAP).²⁷ However, invasive diagnostics may help withdraw anti-bacterial therapy, which may prevent further emergence of multi-resistant organisms in future.^{28,29}
12. The category of bacterial tracheobronchitis is classified into probable and proven categories. They can only be diagnosed in the presence of bronchoscopic findings. We have refrained from using the term microbiologically negative tracheobronchitis as it requires more evidence.
13. Endobronchial stent-associated tracheobronchitis or bronchial anastomotic infections, both fungal and bacterial, are categorized as probable (Table 2).
14. No attempt is made to redefine atypical mycobacterial infections or pulmonary tracheobronchitis in lung transplant recipients and the use of existing definitions from European and North American societies are encouraged until further data emerge.^{30–33}
15. It is preferable to document the use of antibiotics in patients with pneumonia at the time of culture data collection.

Viral infection overview

All viral infections

Cardiothoracic transplant recipients are at an increased risk for viral infections with severe clinical sequelae. Some viral infections have unique considerations and implications in CTTX recipients. The definitions for these viral infections are specifically addressed herein and may be used for epidemiologic, research or registry purposes in CTTX recipients.

Many other non-respiratory viral infections present similarly across SOT recipients. Diagnosis and management of these viral infections have been addressed ade-

Table 2 Infections Associated With Ventilation or Endobronchial Stents

Infection	Signs/symptoms	Radiology	Microbiology	Histopathologic evidence
Ventilator-associated pneumonia (non-invasive or invasive ventilation); patient on ventilator for at least 48 hours continuously	At least one of the following: <ul style="list-style-type: none"> ● Fever >38°C or hypothermia <36.5°C with no other recognized cause ● Leukopenia (<4,000 WBC/mm³) or leukocytosis (≥11,000 WBC/mm³) And at least two of the following: <ul style="list-style-type: none"> ● New-onset purulent sputum <i>OR</i> change in character/quantity of sputum <i>OR</i> increased respiratory secretions suctioned ● New-onset or worsening pleural rub, rales <i>OR</i> bronchial breath sounds ● Worsening gas exchange (O₂ desaturations, PaO₂/FIO₂ ≤240, increased O₂ requirements, increased ventilation demands) 	Two or more serial chest radiographs showing new/progressive infiltrate or consolidation <i>OR</i> one CT scan with at least one of the following: <ul style="list-style-type: none"> ● New/progressive and persistent infiltrate ● Consolidation ● Cavitation 	At least one of the following: <ul style="list-style-type: none"> ● Positive respiratory culture (sputum, bronchial secretions, BAL, bronchial protected sterile brushing). ● ≥5% BAL-obtained cells containing intracellular bacteria on direct microscopic exam. 	Histology (biopsy showing histologic evidence of pneumonia <i>OR</i> positive culture from the sterile tissue <i>ALONE</i>)
Endobronchial stent associated: <ul style="list-style-type: none"> ● Tracheobronchitis ● Bronchial anastomotic infection ● Pneumonia 	At least one of the following: <ul style="list-style-type: none"> ● New-onset purulent sputum <i>OR</i> change in character/quantity of sputum <i>OR</i> increased respiratory secretions suctioned ● New-onset or worsening cough, dyspnea, tachypnea <i>OR</i> pleural rub, rales <i>OR</i> bronchial breath sounds <i>AND</i> endobronchial lesions restricted to the extent of endobronchial stent with or without involvement of anastomosis or other parts of bronchial tree or lung parenchyma	Chest radiograph without: <ul style="list-style-type: none"> ● New or progressive and persistent infiltrate ● Consolidation ● Cavitation ● Nodules <i>OR</i> CT scan without: <ul style="list-style-type: none"> ● New or progressive and persistent infiltrate ● Consolidation ● Cavitation ● Nodules 	<ul style="list-style-type: none"> ● Positive respiratory culture (sputum, bronchial secretions, BAL, bronchial protected sterile brushing) ● ≥5% BAL-obtained cells containing intracellular bacteria on direct microscopic exam ● Positive culture for mold/yeast ● <i>OR</i> positive PCR for mold /yeast ● <i>OR</i> positive GM in the BAL <i>OR</i> at least TWO positive sputum cultures/PCRs of fungal organisms (including <i>Candida</i> species)	Not applicable

quately in other guidelines¹ and therefore will not be addressed herein.

Respiratory viral infections

Respiratory viral infections, including newly emerging viruses, occur frequently in lung transplant recipients.³⁴ Some epidemiologic studies have suggested an association between respiratory viral infection and the development of

bronchiolitis obliterans syndrome (BOS).^{35–40} These studies yielded mixed results and the association between respiratory virus infection and BOS remains unclear.^{41,42} The recent availability of molecular diagnostics, including PCR and multiplex gene techniques for the recovery of many viruses simultaneously from a single specimen, increased the recovery of pathogens in respiratory infections that previously were considered to be of undetermined etiology.⁴² Other viruses have been identified and are of uncer-

Table 3a Respiratory Viral Infection in CTTX

Infection	Signs/symptoms	Radiology	Virology
Respiratory viral infections (RVIs)			
Asymptomatic RVI	None	No changes	Recovery of virus from nasopharynx or bronchoalveolar lavage ^a
Clinical RVI	Two or more of the following: <ul style="list-style-type: none"> ● Fever >38°C ● Rhinorrhea ● Nasal congestion ● Sore throat ● Sneezing ● Chills/rigors ● Myalgia ● Headache AND exclusion of other etiology for symptoms including but not limited to recovery of another pathogen or histopathology for acute rejection	Chest radiograph or CT scan not performed	Lack of confirmatory testing for respiratory viral pathogen (not performed or negative assay)
Upper respiratory tract infection	As for clinical RVI	No evidence of lower respiratory tract Infection	Confirmation of a respiratory viral pathogen
Lower respiratory tract infection	Clinical symptoms (two or more of those listed above for URI) PLUS one or more of the following symptoms of lower respiratory tract involvement: <ul style="list-style-type: none"> ● Cough ● Dyspnea Physical findings (one or more of the following): <ul style="list-style-type: none"> ● Hypoxia (new onset or increasing) ● New or increased O₂ requirement ● New crackles, rales or wheezing Acute respiratory distress syndrome	New/worsening radiographic changes on chest X-ray or CT scan	Confirmation of a respiratory viral pathogen OR histopathologic evidence AND exclusion of AR

^aRespiratory viral infection diagnostic tools: nucleic acid amplification (including PCR methods); tissue (cell) culture, both conventional and rapid; culture (shell-vial/R-mix); indirect and direct immunofluorescence antibody (IFA/DFA) tests; and enzyme immunoassays (EIAs).

tain pathogenicity. Further, with the use of molecular diagnostic and deep gene sequencing techniques, novel respiratory viral pathogens, such as human metapneumovirus, human coronaviruses and bocavirus, have been identified.^{43,44} These discoveries have led to the expansion of the repertoire of respiratory viral pathogens and infections to be considered in any research of the impact of respiratory viral infections after CTTX. Characteristic histopathologic changes on lung biopsy specimens when these viruses are present have not been identified by these methods, such as with CMV and herpes simplex virus (HSV), but efforts continue, demonstrating the multidisciplinary approach to the accurate diagnosis of infection in this population. The standardization of diagnosis and categorization of respira-

tory viral infection is essential for the comprehensive evaluation and generalizability of this growing area of study.

Lower respiratory viral infections (LVRIs) may occur with or without acute rejection. Suspected acute rejection should be looked for if all criteria of LRVIs are fulfilled.

CMV in the lung

Definitions for CMV infection and disease, especially for use in research, have been reported in the literature and used in other studies.^{1,4} The methodology for CMV recovery has shifted at many centers over the past decade from conventional viral culture methods and antigenemia toward quantitative molecular diagnostics, including PCR and hybrid

Table 3b Cytomegalovirus (CMV) in CTTX

CMV infection	Without clinical symptoms		CMV detection in <i>blood</i> by viral culture, antigenemia or molecular diagnostics (DNA-based assay)
CMV pneumonitis (proven)	Including but not limited to: <ul style="list-style-type: none"> • Fever >38°C not attributable to extrapulmonary source • Hypothermia (<36.5°C) • Leucopenia (<4,000 WBC/mm³) • Cough • Dyspnea • Hypoxia (new-onset or increasing) • New or increased O₂ requirement 	New/worsening radiographic changes on chest X-ray or CT scan	Detection of CMV in <i>lung tissue</i> by culture, immunohistochemistry or in situ molecular diagnostics, with OR without CMV detection in <i>blood or BAL</i> by viral culture, antigenemia or molecular diagnostics (DNA-based assay)
CMV pneumonitis (probable) ⁸	New crackles, rales or wheezing As in proven CMV pneumonitis	New/worsening radiographic changes on chest X-ray or CT scan	CMV detection in <i>blood or BAL</i> by viral culture, antigenemia or molecular diagnostics (DNA-based assay)
CMV replication without clinical pneumonitis	Without clinical symptoms	No changes to chest X-ray or CT	CMV detection in <i>BAL</i> by viral culture, antigenemia or molecular diagnostics (DNA-based assay)

capture assays.^{45–47} However, the issues related to the recovery of CMV in BAL fluid in the absence of histopathologic evidence of CMV remain unresolved,⁴⁸ and investigations are ongoing to resolve this issue. Asymptomatic viral shedding in the upper oropharynx by CMV is distinguished from active CMV disease in these definitions and will assist in further assessing the role of CMV in CTTX. In early studies, the recovery of CMV by viral culture in the absence of tissue diagnosis was considered diagnostic of CMV pneumonitis.^{49,50} However, further studies did not suggest that CMV recovery from BAL was predictive of subsequent CMV pneumonitis.^{51–55} With the advent of sophisticated molecular diagnostics, the recovery of CMV from BAL became more specific and reproducible compared with conventional or shell-vial culture,⁵³ and additional studies suggested that CMV viral load in BAL fluid may be correlated with invasive CMV pneumonia.^{2,56,57} However, the utility of CMV viral load in BAL in predicting CMV pneumonitis remains uncertain in studies to date.

CMV diagnostic tools

- Molecular diagnostics (from whole blood, plasma, BAL or tissue).
 - Quantitative DNA PCR or hybrid capture assays.
 - Qualitative PCR.
 - Genotypic resistance testing.
- Antigen pp65.
- Viral culture (conventional or shell-vial centrifugation).

- In situ immunohistochemistry.
- Serology: not recommended for diagnosis.

Definitions for respiratory viral infections are given in Table 3a and 3b.

Fungal infection overview

All fungal infections

CTTX recipients in general and lung transplant recipients in particular have the highest risk of mold infection.⁵⁸ Recently published data suggest the cumulative incidence rate at 1 year to be 8%.^{58,59} Among mold infections, the overwhelming majority of infections are due to *Aspergillus* spp, followed by *Scedopsorium* spp and zygomycetes.⁶⁰ Despite the advancement in anti-fungal therapy, mortality remains at approximately 29% in *Aspergillus* infections.⁶⁰ *Candida* species was noted to be a major pathogen during the early CTTX period, although it is rarely seen in lung transplant recipients in the current era.⁶¹ Although the incidence of invasive candidiasis has remained low in lung transplant recipients, this was the most common fungal infection noted in heart transplant recipients.⁶⁰

Respiratory fungal infections

Fungal infections in lung transplant recipients have certain characteristics that make them unique compared with other

Table 4a Fungal Pneumonia in CTTX

Syndrome ^a	Signs/symptoms	Radiology	Laboratory
Pneumonia Proven: Histology (biopsy showing histologic evidence of parenchymal invasion by fungal hyphae or pseudohyphae) or positive culture from sterile tissue <i>ALONE</i> ; <i>OR</i> with sign/symptoms + radiology + laboratory Probable: Sign/symptoms + radiology + laboratory + negative histology	At least one of the following: <ul style="list-style-type: none"> ● Fever >38°C <i>OR</i> hypothermia <36.5°C with no other recognized cause ● Leukopenia (<4,000 WBC/mm³) <i>OR</i> leukocytosis (≥12,000 WBC/mm³) ● New onset of purulent sputum <i>OR</i> ● Change in character <i>OR</i> quantity of sputum <i>OR</i> respiratory secretions suctioned ● New-onset or worsening cough, dyspnea, tachypnea, or pleural rub, rales or bronchial breath sounds ● Worsening gas exchange (O₂ desaturation, PaO₂/FIO₂ ≤240, increased oxygen requirements or increased ventilation demand) ● Pleural effusion 	Chest radiograph with: <ul style="list-style-type: none"> ● New or progressive and persistent infiltrate ● Consolidation ● Cavitation ● Nodules <i>OR</i> CT scan with at least one of the following ^b : <ul style="list-style-type: none"> ● New or progressive and persistent infiltrate ● Consolidation ● Cavitation ● Nodules 	Single positive culture for mold BAL/blood ^c <i>OR</i> single positive PCR for mold BAL/blood <i>OR</i> positive galactomannan in the BAL; <i>OR</i> at least TWO positive sputum cultures/PCRs of fungal organisms (excluding <i>Candida</i> species)

^aIn the absence of biopsy categorize as probable: In the presence of histologic findings of both acute rejection and fungal invasion it should be classified as acute rejection with proven fungal infection.

^bThe presence of mosaic appearance and ground-glass opacity may represent development of bronchiolitis obliterans syndrome or obliterative bronchiolitis.

^cIsolation of non-pathogenic molds in culture (e.g., *Cladosporium* spp, *Phialemonium*, *Chaetomium*, *Cunninghamella*, *Syncephalastrum*, *Curvularia*, *Dactylaria*, *Graphium* or *Phialophora*) or other non-pathogenic fungi [e.g., *Penicillium* (non-*Marneffii*), *Paecilomyces* or *basidiomycetes*] do not qualify for the “probable” category. They should only be considered in the “proven” category.

SOT recipients as well as other immunocompromised hosts. This includes the presence of certain risk factors, such as airway ischemia and native lung or unique clinical syndromes, including tracheobronchitis, bronchial anastomotic infection and colonization—syndromes observed only in lung transplant recipients (Figure 2).⁶² Rejection syndromes in lung transplant recipients further complicate the clinical presentation. Diagnosis of fungal infection based on histology alone may not be as accurate due to the concomitant presence of acute or chronic rejection in these individuals.²⁴ Similarly, it is not only the unique clinical syndromes of fungal infection that set them apart from the other immunocompromised hosts, but the diagnostic utility of non-invasive testing also is different. Serum galactomannan has markedly lower sensitivity (30%) in lung transplant recipients as compared with other immunocompromised hosts.^{63,64} Similarly, the sensitivity of other serologic markers such as serum cryptococcal or coccidioidal antigen, histoplasma urine antigen may be variable.^{65–68} The use of BAL for GM has resulted in sensitivities of >66% when a 0.58 or 0.66 optical density (OD) index was used as a cutoff.^{69,70} A higher cutoff (1.5 OD) yielded better results in one study.⁷¹ We suggest the use of BAL GM in the diagnosis of invasive aspergillosis (IA) in lung transplant recipi-

ents. Similarly, fungal PCRs, especially from BAL specimens, are more likely to be less sensitive for the diagnosis of disease than BAL specimens from other immunocompromised hosts owing to colonization of the airways. Cell wall components of fungi have also been used in the diagnosis of fungal infections. Currently available β -glucan is non-specific and is negative in cases of cryptococcosis and zygomycosis.⁷² In a recent study of lung transplant recipients, serum β -D-glucan sensitivity was reported to be 93%, whereas specificity was merely 71%.⁷³

The Mycoses Study Group (MSG) and the European Organization for Research and Treatment (EORTC) recently updated the definitions of fungal infections in immunocompromised hosts.³ These definitions represent an excellent attempt to standardize the reporting of fungal infections in studies. However, they fail to address the unique nature of clinical syndromes in lung transplant recipients, particularly colonization, tracheobronchitis and bronchial anastomotic infections.^{8,74,75} Also, the radiologic presentation of invasive mycoses in cardiothoracic organ transplant recipients may not conform to the classical “halo sign” presentation in neutropenic or stem

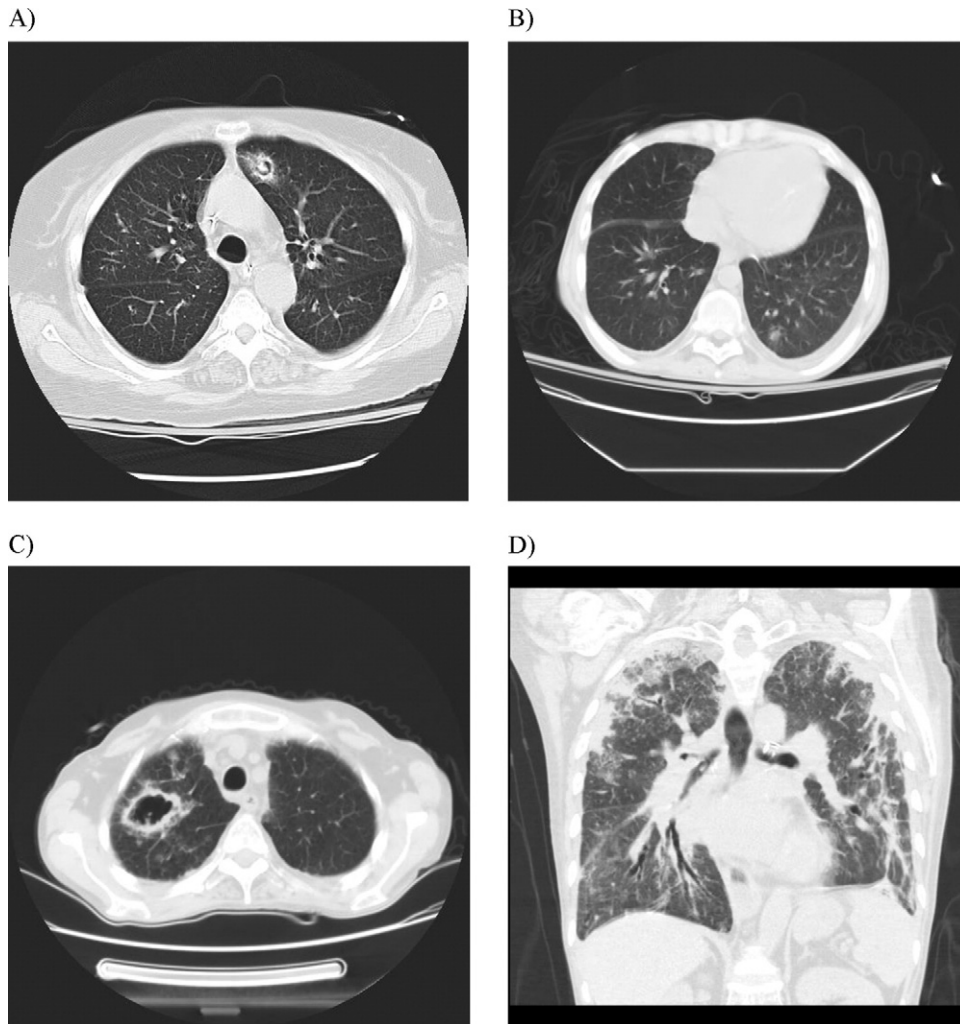

Figure 2 Common radiologic manifestations of proven invasive aspergillosis in lung transplant recipients. (A) Fungal ball. (B) Solitary pulmonary nodule. (C) Cavitary lesion. (D) Multiple consolidation.

cell transplant recipients (Figure 2).⁷⁶ Moreover, the definitions do not account for the differences in the sensitivity of serologic tests, particularly galactomannan in lung transplant recipients.^{69,70,77,78} In addition, the category of possible fungal infection might not be applicable in lung transplant recipients owing to a multitude of possible diagnoses in these patients. The American Society of Transplantation (AST) also put forward a set of definitions to be used in the study of these infections in SOT recipients.¹ The AST definitions do take into account some unique clinical syndromes in lung transplant recipients but lack the detailed description of clinical syndromes. Reported studies of fungal infections in lung transplant recipients used diverse definitions.^{14,79–83} The following sets of definitions are proposed to standardize the reporting of fungal infections, particularly mold and yeast (endemic mycoses, *Candida* spp and *Cryptococcus* spp) infections in CTTX recipients, especially among general and lung transplant recipients. The isolation of non-pathogenic molds or other non-pathogenic fungi in BAL or sputum is not believed to satisfy the microbiologic criteria for the diagnosis of probable invasive fungal infections in these patients without histologic confirma-

tion (Tables 4a and 4b). However, these definitions of fungal infections do not address *Pneumocystis jiroveci* infection, which has previously been adequately defined for use in CTTX.¹

Fungal infection diagnostic tools

- Direct examination by light microscopy (gram, Giemsa and calcofluor stains).
- Culture.
- Histopathology: routine stains (hematoxylin–eosin), special (Gomori methenamine silver, mucicarmine, periodic acid–Schiff), direct immunofluorescence and in situ hybridization).

Histopathologic diagnosis is useful in establishing the diagnosis of endemic fungi because of their distinctive morphology.³ However, confusion may occur when attempting to differentiate the hyaline molds that commonly cause invasive disease.⁸⁴ *Fusarium* spp and *Scedosporium* spp cannot be distinguished from *Aspergillus* spp in tissue sections and even the zygomycetes, which are morphologically quite distinct from *Fusarium* spp,

Table 4b Fungal Tracheobronchitis in CTTX

Syndrome ^a	Signs/symptoms	Radiology	Laboratory
Tracheobronchitis Proven: Histology (biopsy showing histologic evidence of invasion by fungal hyphae or pseudohyphae) or positive culture from the sterile tissue <i>ALONE</i> ; <i>OR</i> with sign/symptoms + radiology + laboratory Probable: Sign/symptoms + radiology + laboratory + negative histology	At least one of the following: <ul style="list-style-type: none"> ● New-onset of purulent sputum <i>OR</i> change in character <i>OR</i> quantity of sputum /respiratory secretions suctioned ● New-onset or worsening cough, dyspnea, tachypnea or bronchial breath sounds <i>AND</i> one or more endobronchial lesions (erythema, ulceration, necrosis and pseudomembrane formation including at the site endobronchial stent) without an alternative diagnosis and without evidence of invasive parenchymal disease (Figure 1c)	Chest radiograph without: <ul style="list-style-type: none"> ● New or progressive and persistent infiltrate ● Consolidation ● Cavitation ● Nodules <i>OR</i> CT scan without: <ul style="list-style-type: none"> ● New or progressive and persistent infiltrate ● Consolidation ● Cavitation ● Nodules 	Single positive culture for mold BAL ^b <i>OR</i> single positive PCR for mold BAL <i>OR</i> positive galactomannan in the BAL <i>OR</i> at least TWO positive sputum cultures/PCRs of fungal organisms (excluding <i>Candida</i> species)

The presence of mosaic appearance and ground-glass opacity may represent development of bronchiolitis obliterans syndrome or obliterative bronchiolitis.

^aIn the absence of biopsy categorized as probable: In the presence of histologic findings of both acute rejection and fungal invasion it should be classified as acute rejection with proven fungal infection.

^bIsolation of non-pathogenic molds in culture (e.g., *Cladosporium* spp, *Phialemonium*, *Chaetomium*, *Cunninghamella*, *Syncephalastrum*, *Curvularia*, *Dactylaria*, *Graphium* or *Phialophora*) or other non-pathogenic fungi [e.g., *Penicillium* (non-*Marneffi*), *Paecilomyces* or *basidiomycetes*] do not qualify for the “probable” category. They should only be considered in the “proven” category.

Scedosporium spp and *Aspergillus* spp, have been confused with those organisms. The two most commonly encountered yeasts in tissue section from cardiothoracic transplant recipients, *Cryptococcus* spp and *Candida* spp,

should be easily distinguished in tissue because of the characteristic round shape of the former. Mucicarmine stain of the capsular material of *Cryptococcus* spp may further aid in its histopathologic identification.⁸⁵

Table 4c Fungal Bronchial Anastomotic Infection in Lung Transplant Recipients

Syndrome ^a	Signs/symptoms	Radiology	Laboratory
Bronchial anastomotic infection Proven: Histology (biopsy showing histologic evidence of invasion by fungal hyphae or pseudohyphae) or positive culture from the sterile tissue <i>ALONE</i> ; <i>OR</i> with sign/symptoms + radiology + laboratory Probable: Sign/symptoms + radiology + laboratory + negative histology	At least one of the following: <ul style="list-style-type: none"> ● New onset of purulent sputum <i>OR</i> change in character <i>OR</i> quantity of sputum <i>OR</i> respiratory secretions suctioned ● New-onset or worsening cough, dyspnea, tachypnea, or bronchial breath sounds <i>AND</i> endobronchial lesions restricted to the site of anastomosis without clinical or histologic involvement of other parts of bronchial tree or lung parenchyma (Figure 1b)	Chest radiograph without: <ul style="list-style-type: none"> ● New or progressive and persistent infiltrate ● Consolidation ● Cavitation ● Nodules <i>OR</i> CT scan without: <ul style="list-style-type: none"> ● New or progressive and persistent infiltrate ● Consolidation ● Cavitation ● Nodules 	Single positive culture for mold in BAL <i>OR</i> single positive PCR for mold in BAL <i>OR</i> positive galactomannan in the BAL <i>OR</i> at least TWO positive sputum cultures/PCRs of fungal organisms (excluding <i>Candida</i> species)

^aIn the absence of biopsy categorize as probable: In the presence of histologic findings of both acute rejection and fungal invasion it should be classified as acute rejection with proven fungal infection.

Table 4d Fungal Colonization in CTTX

Syndrome	Signs/symptoms	Radiology	Laboratory
Colonization	<p><i>ABSENCE</i> of the following:</p> <ul style="list-style-type: none"> ● Fever >38°C <i>OR</i> hypothermia <36.5°C with no other recognized cause ● New-onset of purulent sputum <i>OR</i> change in character <i>OR</i> quantity of sputum <i>OR</i> respiratory secretions suctioned ● New-onset or worsening cough, dyspnea, tachypnea, or pleural rub, rales or bronchial breath sounds <p><i>AND</i> normal-appearing respiratory mucosa <i>OR</i> absence of endobronchial lesions including the anastomotic site and without clinical or histologic evidence of invasive parenchymal disease</p>	<p>Chest radiograph <i>WITHOUT</i>:</p> <ul style="list-style-type: none"> ● New or progressive and persistent infiltrate ● Consolidation ● Cavitation ● Nodules <p><i>OR</i> CT scan without:</p> <ul style="list-style-type: none"> ● New or progressive and persistent infiltrate ● Consolidation ● Cavitation ● Nodules 	<p>Single positive culture for mold BAL/yeast <i>OR</i> single positive PCR for mold/yeast in BAL <i>OR</i> positive galactomannan in the BAL <i>OR</i> at least TWO positive sputum cultures/PCRs of fungal organisms (including <i>Candida</i> species)</p>

- Nucleic acid amplification, including PCR methods and real-time-PCR (e.g., Myc assay available for clinical specimens).
- Enzyme immunoassay (EIA; cryptococcal antigen test, histoplasma antigen test and galactomannan).
- Cell wall component (β -glucan test).

Definitions of fungal pneumonia, tracheobronchitis, bronchial anastomotic infection and colonization in CTTX are given in Tables 4a, 4b, 4c, and 4d, respectively.

Other infectious syndromes in cardiothoracic organ transplant recipients

Non-CTTX-specific infections, such as urinary tract infection (UTI), surgical site infection (SSI), bloodstream infection (BSI), infective endocarditis (IE), *Clostridium difficile* infection (CDI) and skin and soft tissue infections (SSTIs), are not included herein.^{2,86-94} The consensus opinion of the ISHLT ID council encourages the use of previously published international definitions for these infections, which have been well established outside of the CTTX population. The use of these standard definitions will allow for inter-center comparisons of rates and types of infections that should not be significantly impacted by the transplant.

Disclosure statement

Shahid Husain received grant from Pfizer, Astellas, Merck; Nina Singh received grant from Pfizer; Michael Ison received grants, member of speaking bureau and advisory board member for ADMA, Adamas, BioCryst, Chimerix, GlaxoSmithKlein, Roche, ViraCor, Abbott, Abbott Molecular, Astellas, Biogen Idec; Atul Humar received grant, advisory board member and consultant for Roche, Astellas; Andy Fisher received grant, advisory board member and consultant for Medimmune, GSK, Chiesi, Boehringer Ingelheim; Kate Gould member speaking bureau for Pfizer; Lianne G Singer received grants

from Roche, Pfizer, APT; Martha Mooney, Lara Danziger-Isakov, Frauke Mattner, Robin Avery, Robert F. Padera, Leo Lawler, Richard Drew, Amparo Sole, Sean Studer, Patricia Munoz and Margaret Hannan, nothing to disclose.

References

1. Humar A, Michaels M. American Society of Transplantation recommendations for screening, monitoring and reporting of infectious complications in immunosuppression trials in recipients of organ transplantation. *Am J Transplant* 2006;6:262-74.
2. Horan TC, Andrus M, Dudeck MA. CDC/NHSN surveillance definition of health care-associated infection and criteria for specific types of infections in the acute care setting. http://www.cdc.gov/nhsn/PDFs/psc-Manual/17pscNosInfDef_current.pdf. Accessed December 3, 2010.
3. De Pauw B, Walsh TJ, Donnelly JP, et al. Revised definitions of invasive fungal disease from the European Organization for Research and Treatment of Cancer/Invasive Fungal Infections Cooperative Group and the National Institute of Allergy and Infectious Diseases Mycoses Study Group (EORTC/MSG) Consensus Group. *Clin Infect Dis* 2008;46:1813-21.
4. Ljungman P, Griffiths P, Paya C. Definitions of cytomegalovirus infection and disease in transplant recipients. *Clin Infect Dis* 2002;34:1094-7.
5. Mattner F, Fischer S, Weissbrodt H, et al. Post-operative nosocomial infections after lung and heart transplantation. *J Heart Lung Transplant* 2007;26:241-9.
6. Dauber JH, Paradis IL, Dummer JS. Infectious complications in pulmonary allograft recipients. *Clin Chest Med* 1990;11:291-308.
7. Horvath J, Dummer S, Loyd J, et al. Infection in the transplanted and native lung after single lung transplantation. *Chest* 1993;104:681-5.
8. Kramer MR, Denning DW, Marshall SE, et al. Ulcerative tracheobronchitis after lung transplantation. A new form of invasive aspergillosis. *Am Rev Respir Dis* 1991;144:552-6.
9. Flume PA, Egan TM, Paradowski LJ, et al. Infectious complications of lung transplantation. Impact of cystic fibrosis. *Am J Respir Crit Care Med* 1994;149:1601-7.
10. Frist WH, Loyd JE, Merrill WH, et al. Single lung transplantation: a temporal look at rejection, infection, and survival. *Am Surg* 1994;60:94-102.
11. Gottlieb J, Mattner F, Weissbrodt H, et al. Impact of graft colonization with gram-negative bacteria after lung transplantation on the development of bronchiolitis obliterans syndrome in recipients with cystic fibrosis. *Respir Med* 2009;103:743-9.

12. Mattner F, Kola A, Fischer S, et al. Impact of bacterial and fungal donor organ contamination in lung, heart–lung, heart and liver transplantation. *Infection* 2008;36:207-12.
13. Pittet D, Hugonnet S, Harbarth S, et al. Effectiveness of a hospital-wide programme to improve compliance with hand hygiene. *Infection Control Programme. Lancet* 2000;356:1307-12.
14. Aguilar-Guisado M, Givalda J, Ussetti P, et al. Pneumonia after lung transplantation in the RESITRA Cohort: a multicenter prospective study. *Am J Transplant* 2007;7:1989-96.
15. Cantrell D, Shamriz O, Cohen MJ, et al. Hand hygiene compliance by physicians: marked heterogeneity due to local culture? *Am J Infect Control* 2009;37:301-5.
16. Quiros D, Lin S, Larson EL. Attitudes toward practice guidelines among intensive care unit personnel: a cross-sectional anonymous survey. *Heart Lung* 2007;36:287-97.
17. Whitby M, McLaws ML, Ross MW. Why healthcare workers don't wash their hands: a behavioral explanation. *Infect Control Hosp Epidemiol* 2006;27:484-92.
18. Pittet D, Simon A, Hugonnet S, et al. Hand hygiene among physicians: performance, beliefs, and perceptions. *Ann Intern Med* 2004;141:1-8.
19. Mattner F, Ruden AS, Mattner L, et al. Thoracic organ transplantation may not increase the risk of bacterial transmission in intensive care units. *Int J Hyg Environ Health* 2007;210:139-45.
20. Ramirez P, Valencia M, Torres A. Bronchoalveolar lavage to diagnose respiratory infections. *Semin Respir Crit Care Med* 2007;28:525-33.
21. Mamessier E, Milhe F, Badier M, et al. Comparison of induced sputum and bronchoalveolar lavage in lung transplant recipients. *J Heart Lung Transplant* 2006;25:523-32.
22. Riise GC, Kjellstrom C, Ryd W, et al. Inflammatory cells and activation markers in BAL during acute rejection and infection in lung transplant recipients: a prospective, longitudinal study. *Eur Respir J* 1997;10:1742-6.
23. Clelland C, Higenbottam T, Stewart S, et al. Bronchoalveolar lavage and transbronchial lung biopsy during acute rejection and infection in heart–lung transplant patients. Studies of cell counts, lymphocyte phenotypes, and expression of HLA-DR and interleukin-2 receptor. *Am Rev Respir Dis* 1993;147:1386-92.
24. Stewart S, Fishbein MC, Snell GI, et al. Revision of the 1996 working formulation for the standardization of nomenclature in the diagnosis of lung rejection. *J Heart Lung Transplant* 2007;26:1229-42.
25. Manuel O, Humar A, Preiksaitis J, et al. Comparison of quantiferon-TB gold with tuberculin skin test for detecting latent tuberculosis infection prior to liver transplantation. *Am J Transplant* 2007;7:2797-801.
26. Yousem SA, Berry GJ, Cagle PT, et al. Revision of the 1990 working formulation for the classification of pulmonary allograft rejection: Lung Rejection Study Group. *J Heart Lung Transplant* 1996;15:1-15.
27. A randomized trial of diagnostic techniques for ventilator-associated pneumonia. *N Engl J Med* 2006;355:2619–30.
28. Kwon Y, Milbrandt EB, Yende S. Diagnostic techniques for ventilator-associated pneumonia: conflicting results from two trials. *Crit Care* 2009;13:303.
29. Fagon JY, Chastre J, Wolff M, et al. Invasive and noninvasive strategies for management of suspected ventilator-associated pneumonia. A randomized trial. *Ann Intern Med* 2000;132:621-30.
30. Chalermkulrat W, Sood N, Neuringer IP, et al. Non-tuberculous mycobacteria in end stage cystic fibrosis: implications for lung transplantation. *Thorax* 2006;61:507-13.
31. Griffith DE, Aksamit T, Brown-Elliott BA, et al. An official ATS/IDSA statement: diagnosis, treatment, and prevention of nontuberculous mycobacterial diseases. *Am J Respir Crit Care Med* 2007;175:367-416.
32. Torre-Cisneros J, Doblas A, Aguado JM, et al. Tuberculosis after solid-organ transplant: incidence, risk factors, and clinical characteristics in the RESITRA (Spanish Network of Infection in Transplantation) cohort. *Clin Infect Dis* 2009;48:1657-65.
33. Aguado JM, Torre-Cisneros J, Fortun J, et al. Tuberculosis in solid-organ transplant recipients: consensus statement of the group for the study of infection in transplant recipients (GESITRA) of the Spanish Society of Infectious Diseases and Clinical Microbiology. *Clin Infect Dis* 2009;48:1276-84.
34. Hopkins P, McNeil K, Kermeen F, et al. Human metapneumovirus in lung transplant recipients and comparison to respiratory syncytial virus. *Am J Respir Crit Care Med* 2008;178:876-81.
35. Weinberg A, Zamora MR, Li S, et al. The value of polymerase chain reaction for the diagnosis of viral respiratory tract infections in lung transplant recipients. *J Clin Virol* 2002;25:171-5.
36. Milstone AP, Brumble LM, Barnes J, et al. A single-season prospective study of respiratory viral infections in lung transplant recipients. *Eur Respir J* 2006;28:131-7.
37. Gottlieb J, Schulz TF, Welte T, et al. Community-acquired respiratory viral infections in lung transplant recipients: a single season cohort study. *Transplantation* 2009;87:1530-7.
38. Kumar D, Erdman D, Keshavjee S, et al. Clinical impact of community-acquired respiratory viruses on bronchiolitis obliterans after lung transplant. *Am J Transplant* 2005;5:2031-6.
39. Khalifah AP, Hachem RR, Chakinala MM, et al. Respiratory viral infections are a distinct risk for bronchiolitis obliterans syndrome and death. *Am J Respir Crit Care Med* 2004;170:181-7.
40. Engelmann I, Welte T, Fuhner T, et al. Detection of Epstein–Barr virus DNA in peripheral blood is associated with the development of bronchiolitis obliterans syndrome after lung transplantation. *J Clin Virol* 2009;45:47-53.
41. Weinberg A, Hodges TN, Li S, et al. Comparison of PCR, antigenemia assay, and rapid blood culture for detection and prevention of cytomegalovirus disease after lung transplantation. *J Clin Microbiol* 2000;38:768-72.
42. Kumar D, Husain S, Chen MH, et al. A prospective molecular surveillance study evaluating the clinical impact of community-acquired respiratory viruses in lung transplant recipients. *Transplantation* 2010;89:1028-33.
43. Jartti T, van den HB, Garofalo RP, et al. Metapneumovirus and acute wheezing in children. *Lancet* 2002;360:1393-4.
44. Kesebir D, Vazquez M, Weibel C, et al. Human bocavirus infection in young children in the United States: molecular epidemiological profile and clinical characteristics of a newly emerging respiratory virus. *J Infect Dis* 2006;194:1276-82.
45. Maurer JR, Tullis DE, Scavuzzo M, et al. Cytomegalovirus infection in isolated lung transplantations. *J Heart Lung Transplant* 1991;10:647-9.
46. Bailey TC, Buller RS, Ettinger NA, et al. Quantitative analysis of cytomegalovirus viremia in lung transplant recipients. *J Infect Dis* 1995;171:1006-10.
47. Ettinger NA, Bailey TC, Trulock EP, et al. Cytomegalovirus infection and pneumonitis. Impact after isolated lung transplantation. *Am Rev Respir Dis* 1993;147:1017-23.
48. Kotton CN, Kumar D, Caliendo AM, et al. International consensus guidelines on the management of cytomegalovirus in solid organ transplantation. *Transplantation* 2010;89:779-95.
49. Gutierrez CA, Chaparro C, Krajden M, et al. Cytomegalovirus viremia in lung transplant recipients receiving ganciclovir and immune globulin. *Chest* 1998;113:924-32.
50. Solans EP, Yong S, Husain AN, et al. Bronchioloalveolar lavage in the diagnosis of CMV pneumonitis in lung transplant recipients: an immunocytochemical study. *Diagn Cytopathol* 1997;16:350-2.
51. Riise GC, Andersson R, Bergstrom T, et al. Quantification of cytomegalovirus DNA in BAL fluid: a longitudinal study in lung transplant recipients. *Chest* 2000;118:1653-60.
52. Stephan F, Fajac A, Grenet D, et al. Predictive value of cytomegalovirus DNA detection by polymerase chain reaction in blood and bronchoalveolar lavage in lung transplant patients. *Transplantation* 1997;63:1430-5.
53. Chemaly RF, Yen-Lieberman B, Chapman J, et al. Clinical utility of cytomegalovirus viral load in bronchoalveolar lavage in lung transplant recipients. *Am J Transplant* 2005;5:544-8.
54. Chemaly RF, Yen-Lieberman B, Castilla EA, et al. Correlation between viral loads of cytomegalovirus in blood and bronchoalveolar lavage specimens from lung transplant recipients determined by histology and immunohistochemistry. *J Clin Microbiol* 2004;42:2168-72.

55. Zedtwitz-Liebenstein K, Jaksch P, Burgmann H, et al. Evaluation of interleukin-6 and interleukin-10 in lung transplant patients with human cytomegalovirus infection. *Clin Transplant* 2009;23:687-91.
56. Westall GP, Michaelides A, Williams TJ, et al. Human cytomegalovirus load in plasma and bronchoalveolar lavage fluid: a longitudinal study of lung transplant recipients. *J Infect Dis* 2004;190:1076-83.
57. Bewig B, Haacke TC, Troke A, et al. Detection of CMV pneumonitis after lung transplantation using PCR of DNA from bronchoalveolar lavage cells. *Respiration* 2000;67:166-72.
58. Kubak BM. Fungal infection in lung transplantation. *Transpl Infect Dis* 2002;4(suppl 3):24-31.
59. Pappas PG, Alexander BD, Andes DR, et al. Invasive fungal infections among organ transplant recipients: results of the Transplant-Associated Infection Surveillance Network (TRANSNET). *Clin Infect Dis* 2010;50:1101-11.
60. Neofytos D, Fishman JA, Horn D, et al. Epidemiology and outcome of invasive fungal infections in solid organ transplant recipients. *Transpl Infect Dis* 2010;12:220-9.
61. Hadjiliadis D, Howell DN, Davis RD, et al. Anastomotic infections in lung transplant recipients. *Ann Transplant* 2000;5:13-9.
62. Husain S. Unique characteristics of fungal infections in lung transplant recipients. *Clin Chest Med* 2009;30:307-13.
63. Husain S, Kwak EJ, Obman A, et al. Prospective assessment of *Platelia Aspergillus* galactomannan antigen for the diagnosis of invasive aspergillosis in lung transplant recipients. *Am J Transplant* 2004;4:796-802.
64. Pfeiffer CD, Fine JP, Safdar N. Diagnosis of invasive aspergillosis using a galactomannan assay: a meta-analysis. *Clin Infect Dis* 2006;42:1417-27.
65. Singh N, Alexander BD, Lortholary O, et al. Pulmonary cryptococcosis in solid organ transplant recipients: clinical relevance of serum cryptococcal antigen. *Clin Infect Dis* 2008;46:e12-8.
66. Hage C, Kleiman MB, Wheat LJ. Histoplasmosis in solid organ transplant recipients. *Clin Infect Dis* 2010;50:122-3.
67. Cuellar-Rodriguez J, Avery RK, Lard M, et al. Histoplasmosis in solid organ transplant recipients: 10 years of experience at a large transplant center in an endemic area. *Clin Infect Dis* 2009;49:710-6.
68. Assi MA, Binnicker MJ, Wengenack NL, et al. Disseminated coccidioidomycosis in a liver transplant recipient with negative serology: use of polymerase chain reaction. *Liver Transpl* 2006;12:1290-2.
69. Husain S, Clancy CJ, Nguyen MH, et al. Performance characteristics of the platelia *Aspergillus* enzyme immunoassay for detection of *Aspergillus* galactomannan antigen in bronchoalveolar lavage fluid. *Clin Vaccine Immunol* 2008;15:1760-3.
70. Husain S, Paterson DL, Studer SM, et al. *Aspergillus* galactomannan antigen in the bronchoalveolar lavage fluid for the diagnosis of invasive aspergillosis in lung transplant recipients. *Transplantation* 2007;83:1330-6.
71. Pasqualotto AC, Xavier MO, Sanchez LB, et al. Diagnosis of invasive aspergillosis in lung transplant recipients by detection of galactomannan in the bronchoalveolar lavage fluid. *Transplantation* 2010;90:306-11.
72. Pickering JW, Sant HW, Bowles CA, et al. Evaluation of a (1→3)-beta-D-glucan assay for diagnosis of invasive fungal infections. *J Clin Microbiol* 2005;43:5957-62.
73. Alexander BD, Smith PB, Davis RD, et al. The (1,3)β-D-glucan test as an aid to early diagnosis of invasive fungal infections following lung transplantation. *J Clin Microbiol* 2010;48:4083-8.
74. Nunley DR, Ohori P, Grgurich WF, et al. Pulmonary aspergillosis in cystic fibrosis lung transplant recipients. *Chest* 1998;114:1321-9.
75. Nunley DR, Gal AA, Vega JD, et al. Saprophytic fungal infections and complications involving the bronchial anastomosis following human lung transplantation. *Chest* 2002;122:1185-91.
76. Singh N, Husain S. *Aspergillus* infections after lung transplantation: clinical differences in type of transplant and implications for management. *J Heart Lung Transplant* 2003;22:258-66.
77. Clancy CJ, Jaber RA, Leather HL, et al. Bronchoalveolar lavage galactomannan in diagnosis of invasive pulmonary aspergillosis among solid-organ transplant recipients. *J Clin Microbiol* 2007;45:1759-65.
78. Husain S, Kwak EJ, Obman A, et al. Prospective assessment of *Platelia Aspergillus* galactomannan antigen for the diagnosis of invasive aspergillosis in lung transplant recipients. *Am J Transplant* 2004;4:796-802.
79. Husain S, Paterson DL, Studer S, et al. Voriconazole prophylaxis in lung transplant recipients. *Am J Transplant* 2006;6:3008-16.
80. Weigt SS, Elashoff RM, Huang C, et al. *Aspergillus* colonization of the lung allograft is a risk factor for bronchiolitis obliterans syndrome. *Am J Transplant* 2009;9:1903-11.
81. Cadena J, Levine DJ, Angel LF, et al. Antifungal prophylaxis with voriconazole or itraconazole in lung transplant recipients: hepatotoxicity and effectiveness. *Am J Transplant* 2009;9:2085-91.
82. Sole A, Morant P, Salavert M, et al. *Aspergillus* infections in lung transplant recipients: risk factors and outcome. *Clin Microbiol Infect* 2005;11:359-65.
83. Sole A, Salavert M. Fungal infections after lung transplantation. *Curr Opin Pulm Med* 2009;15:243-53.
84. Arthurs SK, Eid AJ, Deziel PJ, et al. The impact of invasive fungal diseases on survival after lung transplantation. *Clin Transplant* 2010;24:341-8.
85. Vance AM. The use of the mucicarmine stain for a rapid presumptive identification of *Cryptococcus* from culture. *Am J Med Technol* 1961;27:125-8.
86. Lopez J, Revilla A, Vilacosta I, et al. Definition, clinical profile, microbiological spectrum, and prognostic factors of early-onset prosthetic valve endocarditis. *Eur Heart J* 2007;28:760-5.
87. Calandra T, Cohen J. The international sepsis forum consensus conference on definitions of infection in the intensive care unit. *Crit Care Med* 2005;33:1538-48.
88. Cicalini S, Puro V, Angeletti C, et al. Broadened definition for hospital-acquired infective endocarditis. *Clin Infect Dis* 2004;39:1084-5.
89. Cecchi E, Parrini I, Chinaglia A, et al. New diagnostic criteria for infective endocarditis. A study of sensitivity and specificity. *Eur Heart J* 1997;18:1149-56.
90. Durack DT, Lukes AS, Bright DK. New criteria for diagnosis of infective endocarditis: utilization of specific echocardiographic findings. *Am J Med* 1994;96:200-9.
91. McDonald LC, Coignard B, Dubberke E, et al. Recommendations for surveillance of *Clostridium difficile*-associated disease. *Infect Control Hosp Epidemiol* 2007;28:140-5.
92. Mermel LA, Allon M, Bouza E, et al. Clinical practice guidelines for the diagnosis and management of intravascular catheter-related infection: 2009 update by the Infectious Diseases Society of America. *Clin Infect Dis* 2009;49:1-45.
93. Solomkin JS, Mazuski JE, Bradley JS, et al. Diagnosis and management of complicated intra-abdominal infection in adults and children: guidelines by the Surgical Infection Society and the Infectious Diseases Society of America. *Clin Infect Dis* 2010;50:133-64.
94. Stevens DL, Bisno AL, Chambers HF, et al. Practice guidelines for the diagnosis and management of skin and soft-tissue infections. *Clin Infect Dis* 2005;41:1373-406.